# Tavole anatomiche

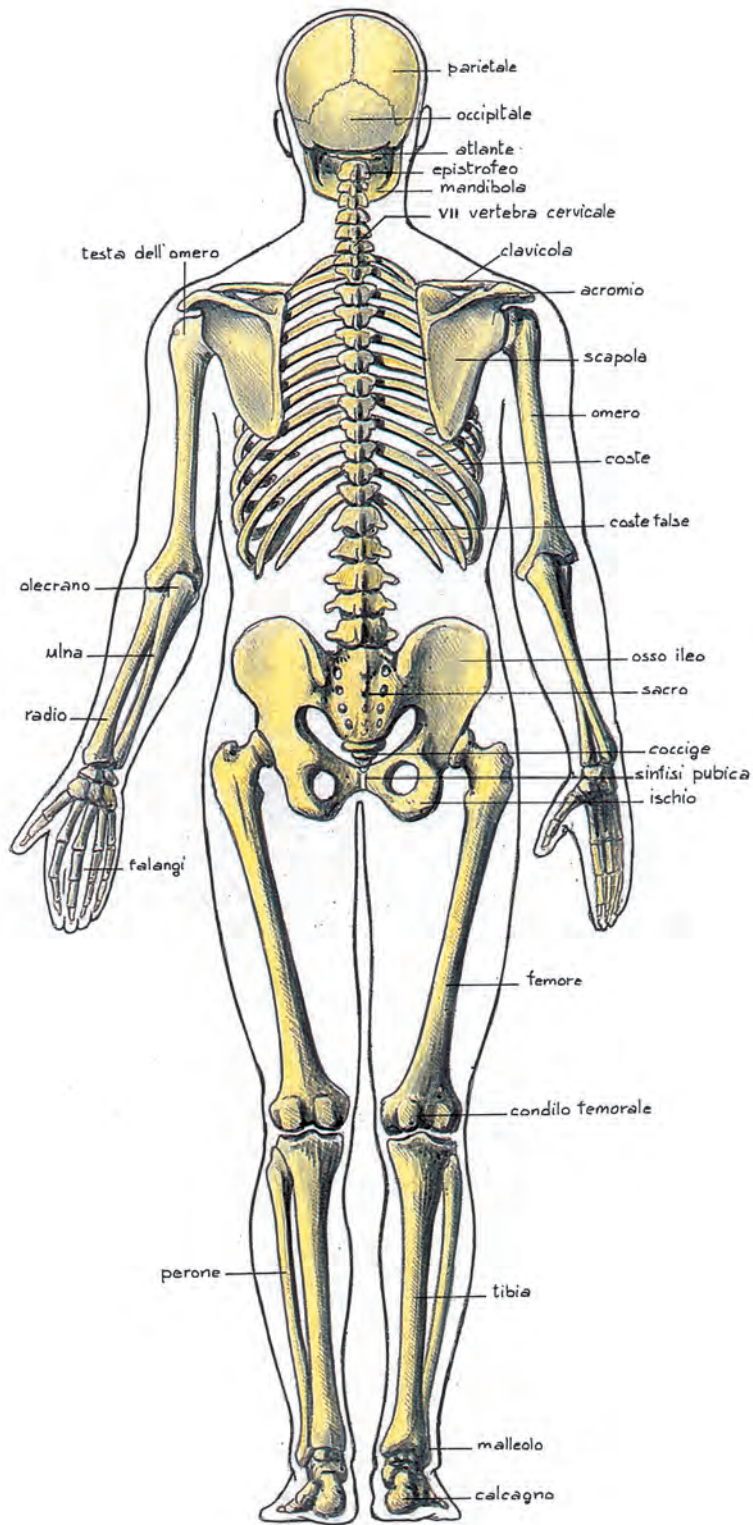

Tav. 2 Lo scheletro - visione posteriore.



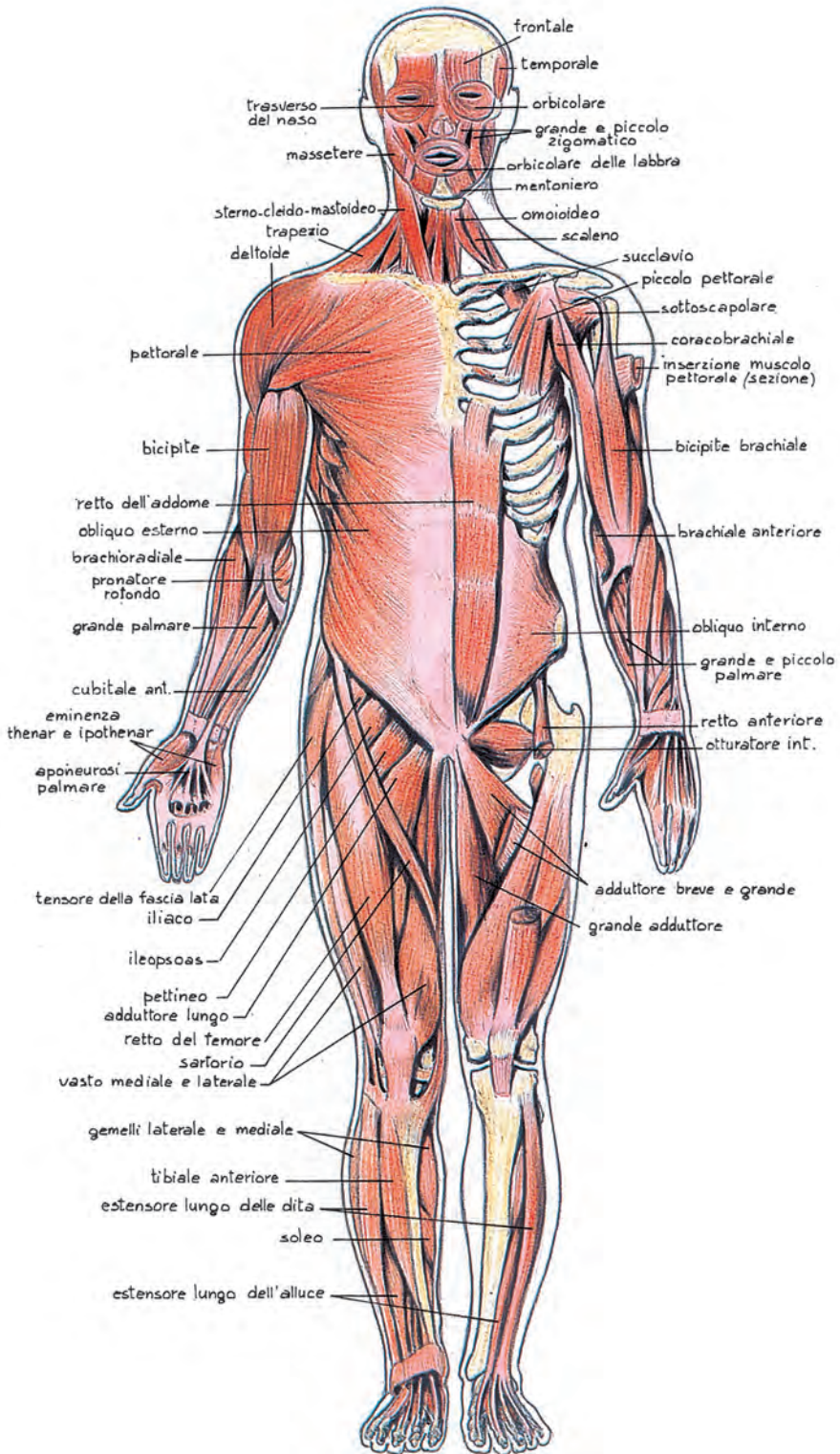

Tav. 3 La muscolatura anteriore.





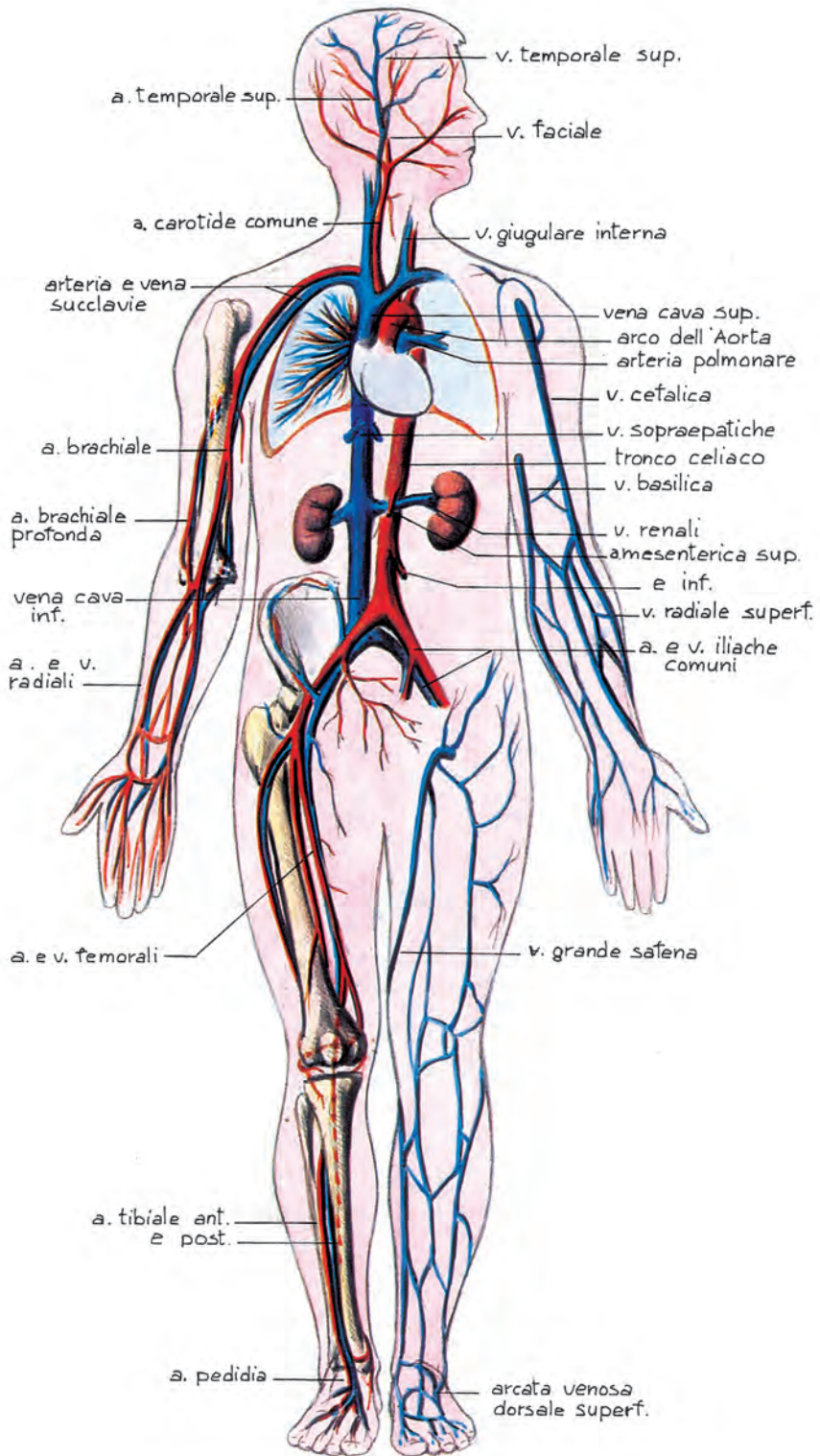

Tav. 7 L'apparato circolatorio - schema generale.